# Premotor Gray Matter Volume is Associated with Clinical Findings in Idiopathic and Genetically Determined Parkinson's Disease

K. Reetz<sup>1,2</sup>, H.R. Siebner<sup>2,4</sup>, C. Gaser<sup>3</sup>, J. Hagenah<sup>1</sup>, C. Buechel<sup>2,5</sup>, M. Kasten<sup>6</sup>, D. Petersen<sup>7</sup>, P.P. Pramstaller<sup>8</sup>, C. Klein<sup>1</sup> and F. Binkofksi<sup>\*,1,2</sup>

<sup>1</sup>Department of Neurology, University of Luebeck, 23538 Luebeck, Germany

<sup>2</sup>Imaging Center NeuroImage Nord, 20246 Hamburg, Germany

<sup>3</sup>Department of Psychiatry, University of Jena, 07743 Jena, Germany

<sup>4</sup>Department of Neurology, University of Kiel, 24105 Kiel, Germany

<sup>5</sup>Department of Systems Neuroscience, University Medical Center Hamburg Eppendorf, Germany 20246 Hamburg, Germany

<sup>6</sup>Department of Psychiatry, University of Luebeck, 23538 Luebeck, Germany

<sup>7</sup>Institute of Neuroradiology, University of Luebeck, Germany

<sup>8</sup>Departments of Neurology, Central Hospital and Genetic Medicine, EURAC-Research, 38100 Bolzano-Bozen, Italy

**Abstract:** In the present voxel-based morphometric study, we investigated whether the severity and duration of disease are associated with alterations in gray matter volume (GMV) in symptomatic *Parkin* mutation carriers (*sPARKIN*-MC) and patients with idiopathic Parkinson's disease (iPD). Regression analyses revealed different negative correlations between GMV in cortical motor areas and the severity as well as the disease duration in *sPARKIN*-MC and iPD patients. *SPARKIN*-MC showed a less involvement of cortical motor areas, in particular in the supplementary motor area (SMA) than iPD patients. Specifically, in iPD patients, but not in *sPARKIN*-MC, there was a negative correlation between the SMA degeneration and the UPDRS-II item freezing. The different degeneration patterns may mirror diverse kinetics of the disease progress in these two groups of PD patients with different underlying etiologies.

Keywords: Parkin mutation carriers, Parkinson's disease, supplemetary motor area, voxel-based morphometry.

## **INTRODUCTION**

Although the origin of the disease currently remains unknown in the majority of patients with idiopathic Parkinson's disease (iPD), about 5% of all cases are associated with a mutation in a single gene. A monogenic cause is much more frequent among patients with early-onset parkinsonism (10-20%), of which mutations in the *Parkin* gene are the most common known cause [1]. Although there is substantial clinical overlap, *Parkin*-associated PD tends to manifest earlier, has a milder course and a better response to levodopa than iPD patients [2].

While some previous MR-based morphometric studies failed to show regional differences in cortical volume between iPD patients and controls [3], other morphometric studies found a reduction of gray matter volume (GMV) in frontal [3, 4], temporal [3-5] and parietal areas [4], hippocampus [5] and anterior cingulate cortex [5]. Here, we used voxel-based morphometry (VBM) to test for a linear relationship between clinical features of PD and regional GMV. Since we made the clinical observation that the symptomatic *Parkin* mutation carriers (*sPARKIN*-MC) had less freezing problems than iPD patients, special emphasis was placed on the investigation of the pathoanatomical basis of this differential clinical manifestation.

# **METHODS**

We compared structural MR-images of 9 sPARKIN-MC, identified in large-scale genetic studies [6], (two females, mean age:  $52.3 \pm 3.8$  years) and 14 iPD patients (eight females, mean age:  $50.9 \pm 1.1$  years) with 24 age- and sexmatched healthy controls (11 females, mean age:  $52.1 \pm 1.5$ years). The motor section of the Unified Parkinson's Disease Rating Scale (UPDRS-III) and a standardized clinical psychiatric examination including screening for dementia (Mini-Mental State Examination [MMSE] were performed. Details of demographic and clinical findings have been published elsewhere [7]. None of the participants suffered from dementia. All subjects and patients gave their informed written consent for participation in this study, which was approved by the local ethics committee in accordance with the ethical standards in the declaration of Helsinki.

 $T_1$ -weighted FLASH-3D MR-images (echo time [TE] = 5ms; repetition time [TR] = 15ms; flip angle = 30°; voxel size 1x1x1 mm<sup>3</sup>) were assessed on a 1.5 T scanner (Symphony, Siemens, Erlangen, Germany). Morphometric analy-

<sup>\*</sup>Address correspondence to this author at the Department of Neurology, University of Luebeck, 23538 Luebeck, Germany;

E-mail: ferdinand.binkofski@neuro.uni-luebeck.de

ses were performed using SPM2 software (FIL, London, www.fil.ion.ucl.ac.uk/spm) and the modified VBM protocol. Details of the VBM procedure are described elsewhere [8].

VBM employed a categorical comparison between patients and controls (ANOVA; GMV threshold: 0.25) as well as simple regression analyses with motor scores and disease duration as explanatory variables. We hypothesized that regional changes in GMV would occur primarily in the supplementary motor area (SMA), primary motor cortex (M1) and premotor cortex (PMC). Given our *a-priori* hypothesis, we applied a region-of-interest analysis for voxels within these primary and premotor areas using the WFU-PickAtlas (ANSIR, Wake Forest University) as anatomical reference. The statistical threshold was set at pFDR < 0.05 after correction for whole brain volume. For region-of-interest analysis, small volume correction (SVC) was applied using a spherical volume of 8 mm.

# RESULTS

While mean UPDRS-III scores were matched between groups (s*PARKIN*-MC = 22.0  $\pm$  4.3; iPD patients = 22.7  $\pm$  3.3; *t*-test: p = 0.89), the item "freezing" in the UPDRS-II showed trend towards a difference: s*PARKIN*-MC reached a median of 0.50 (range: 0–1) and iPD patients of 1.00 (range: 0–3; Wilcoxon-test p = 0.06). There was no difference in mean disease duration, defined as time from symptom onset, between groups (s*PARKIN*-MC = 14  $\pm$  3.1 years vs. iPD patients = 12.1  $\pm$  1.0 years; *t*-test: p = 0.49).

Voxel-by-voxel comparison of cortical GMV revealed no significant differences between s*PARKIN*-MC, iPD patients, and age- and sex-matched healthy controls. Within-group regression analysis showed an inverse linear relationship between total UPDRS-III scores and regional GMV in left SMA, left M1, right ventral PMC and bilateral dorsal PMC in iPD patients (Table 1). In *sPARKIN*-MC only the dorsal

Table 1. Coordinates and Gray Matter Values for Cortical Motor Areas in sPARKIN-MC and iPD Pati	ents
---	------

Region	Side	MNI Coordinates in mm			<b>T-Value</b>	Z-Score	pFDR (SVC)
		x	У	z			
				Regression analy	sis with UPDRSIII		
				a) sPAI	RKIN-MC		
SMA	-	-	-	-	-	-	-
dPMC	R	22	-7	60	7.76	4.04	0.009
dPMC	L	-26	-12	61	6.38	3.70	0.015
b) iPD patients							
SMA	L	-3	4	60	4.59	3.42	0.048
M1	L	-63	-6	27	4.35	3.31	0.021
vPMC	R	64	8	19	5.57	3.84	0.014
dPMC	R	31	10	63	4.96	3.59	0.031
dPMC	L	-63	-5	28	4.86	3.55	0.019
				Regression analysi	s with freezing score		
a) sPARKIN-M	С						
SMA	-	-	-	-	-	-	-
b) iPD patients							
SMA	L	-2	4	66	6.92	4.31	0.002
SMA	L	-6	24	61	5.06	3.63	0.023
				Regression analysis	with disease duration		
			Γ	a) sPAI	RKIN-MC		
SMA	-	-	-	-	-	-	-
b) iPD patients		1	1				
SMA	L	-18	-8	65	3.95	3.10	0.046
M1	R	24	-28	63	4.92	3.58	0.031
dPMC	L	-45	-10	39	4.92	3.58	0.015

dPMC: dorsal premotor cortex, vPMC: ventral premotor cortex M1: primary motor cortex, SMA: supplementary motor area.

PMC showed a bilateral decrease in GMV with increasing UPDRS-III scores. When correlating the morphometric data with the clinicial UPDRS-II item which scores "freezing", regression analysis revealed a linear GMV decrease with freezing in the left SMA (as well as a trend in the right SMA) in the iPD group (Table 1, Fig. 1) but not in the *sPARKIN*-MC group. When using mean disease duration as explanatory variable, a linear decrease in GMV with disease duration was found in left dorsal PMC, right M1 and left SMA, again only in iPD patients (Table 1).

The clinical regression analysis with the freezing item, obtained from the UPDRS-II revealed a decrease in GMV in the SMA in iPD patients (none in *sPARKIN*-MC). On the right side the negative correlation plot of the regression analysis between the freezing item (UPDRS-II) and the decrease in grey matter density in the SMA (x = -2. y = 4, z = 66, Z = 4.31, pFDR = 0.002, R = 0.89) in iPD patients is displayed (for better visualisation a threshold p < 0.05 was used).

#### DISCUSSION

Using whole-brain VBM, we found a gradual reduction in GMV in cortical motor areas that shows a linear relation to the severity of individual motor symptoms and duration of disease in iPD patients. This linear relationship between motor symptoms and cortical VBM was less pronounced in the *sPARKIN*-MC group, especially in the SMA. This may represent an anatomical correlate of the clinical observation that *sPARKIN*-MC have slower progression of disease and show less freezing problems than iPD patients [6].

In *sPARKIN*-MC, a linear decrease in GMV with the severity of motor symptoms was only significant in the dorsal PMC, and there was no clear relationship between GMV in motor cortical areas and disease duration. The weaker relationship between cortical GMV and clinical features of PD might indicate that cortical motor structures are less affected by neurodegeneration in *sPARKIN*-MC than in iPD patients. A relative sparing of cortical motor areas might at least partially account for the slower and more symmetric

onset of symptoms, the better response to L-Dopa and the generally favourable outcome in s*PARKIN*-MC [6].

Only patients with iPD displayed a linear reduction in GMV with the severity of motor symptoms in the rostral SMA. They also had more freezing problems than sPARKIN-MC, and showed a linear decrease in GMV in the SMA depending on the individual freezing score. These observations tie in with current concepts of the role of the SMA in motor dysfunction in iPD, especially freezing. The SMA belongs to the mesial initiation motor system, whereas the lateral premotor areas are part of the lateral integrative motor system [9]. A malfunction of the mesial motor areas in iPD patients have been reported in several electrophysiological and neuroimaging studies, and may constitute a functional correlate for the difficulties to initiate movements internally and to the clinically observed freezing problems in iPD patients. A decreased activity of the rostral SMA, anterior cingulate cortex, and lateral prefrontal cortex was found in iPD patients during the execution of free chosen hand [10] or complex finger movements [11] as demonstrated by PET and functional MRI. Accordingly, electroencephalographic (EEG) studies showed a relative "deactivation" of the fronto-central cortex in the preparation phase of finger movements [12] and a shortened period of pre-movement desynchronisation in the alpha- and beta-frequency bands [13] in iPD patients. These results have been interpreted as evidence for a deficient activity of the SMA via the medial premotor basal ganglia loop in untreated iPD patients.

A correlation between the degeneration of the lateral PMC and the severity of motor symptoms was found in both groups of patients. The dorsal PMC is supposed to play a crucial role in the preparation of externally triggered movements (e.g. through sensory stimuli) [14], and therefore it seems to be predominantly active during the planning and execution of sensory guided movements [15]. Event related EEG studies showed a movement related increase in activity of the dorsal PMC in PD patients [12]. Also in PET and functional MRI studies, an increased activity of the dorsal PMC could be observed during sequential finger movements

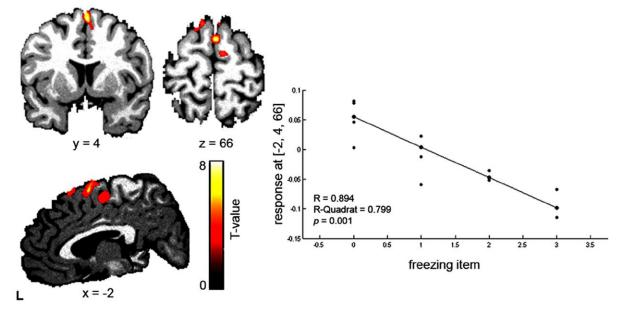

Fig. (1). Clinical correlation between the UPDRS-II freezing item in iPD patients.

[16], complex finger movements [11] and free choice finger movements. The increased activity in the dorsal PMC has been interpreted as a sign for a compensatory reorganization of the motor system with stronger use of the cerebelloparieto-premotor loops as a reaction to the deficient function of the medial PMC and the basal ganglia loop [16]. The results of the present morphometric study raise the possibility that the capacity to compensate in this lateral premotor loop may fade during the course of disease with increasing severity of symptoms. This hypothesis remains to be addressed in future studies.

### CONCLUSIONS

The present results show that MRI morphometry in conjunction with genetic and clinical characterization of patients provides a powerful tool to achieve a better understanding of the morphometric correlates and regional function-structure relationships in genetically determined PD and iPD.

# **ACKNOWLEDGEMENTS**

The study was supported by grants of the Deutsche Forschungsgemeinschaft (Kl-1134-2-2, Kl-1134-3-1, RE 2841/1-1), the Parkinson's Disease Foundation and the South Tyrolean Parkinson Association. CB (01GO0510), HS (01GO0511), and FB (01GO05102) were supported by a structural grant of the Bundesministerium für Bildung und Forschung (BMBF) to NeuroImageNord. CK, HS and FB were further sponsored by the EU-FP6-Grant (GENPARK; EU-LSHB-CT-2006-037544). Position of CK was supported by the Volkswagen Foundation, and KR (E06-2008) and CK by intramural grants from the Medical Faculty, University of Luebeck.

## REFERENCES

- [1] Klein C, Schlossmacher MG. Parkinson disease genetics: Implications for neurological care. Nat Clin Neurol 2006; 2(3): 136-46.
- [2] Lohmann E, Periquet M, Bonifati V, et al. How much phenotypic variation can be attributed to parkin genotype? Ann Neurol 2003; 54(2): 176-85.
- [3] Burton EJ, McKeith IG, Burn DJ, Williams ED, O'Brien JT. Cerebral atrophy in Parkinson's disease with and without dementia: a

Received: January 20, 2008

comparison with Alzheimer's disease, dementia with Lewy bodies and controls. Brain 2004; 127(Pt 4): 791-800.

- [4] Hu MT, White SJ, Chaudhuri KR, et al. Correlating rates of cerebral atrophy in Parkinson's disease with measures of cognitive decline. J Neural Transm 2001; 108(5): 571-80.
- Summerfield C, Junque C, Tolosa E, et al. Structural brain changes [5] in Parkinson disease with dementia: a voxel-based morphometry study. Arch Neurol 2005; 62(2): 281-5.
- [6] Klein C, Pramstaller PP, Kis B, et al. Parkin deletions in a family with adult-onset, tremor-dominant parkinsonism: expanding the phenotype. Ann Neurol 2000; 48(1): 65-71.
- [7] Reetz K, Gaser C, Klein C, et al. Structural findings in the basal ganglia in genetically determined and idiopathic Parkinson's disease. Movement Disorders; in press.
- Binkofski F, Reetz K, Gaser Ĉ, et al. Morphometric fingerprint of [8] asymptomatic Parkin and PINK1 mutation carriers in the basal ganglia. Neurology 2007; 69(9): 842-50.
- [9] Jeannerod M. [Contribution of JM Charcot to the study of motor localizations in man]. Rev Neurol (Paris) 1994; 150(8-9): 536-42.
- [10] Jahanshahi M, Jenkins IH, Brown RG, et al. Self-initiated versus externally triggered movements. I. An investigation using measurement of regional cerebral blood flow with PET and movementrelated potentials in normal and Parkinson's disease subjects. Brain 1995; 118 (Pt 4): 913-33.
- Buhmann C, Binkofski F, Klein C, et al. Motor reorganization in [11] asymptomatic carriers of a single mutant Parkin allele: a human model for presymptomatic parkinsonism. Brain 2005; 128(Pt 10): 2281-90.
- [12] Cunnington R, Lalouschek W, Dirnberger G, et al. A medial to lateral shift in pre-movement cortical activity in hemi-Parkinson's disease. Clin Neurophysiol 2001; 112(4): 608-18.
- [13] Brown P, Marsden CD. Bradykinesia and impairment of EEG desynchronization in Parkinson's disease. Mov Disord 1999; 14(3): 423-9.
- [14] Grafton ST, Fagg AH, Arbib MA. Dorsal premotor cortex and conditional movement selection: A PET functional mapping study. J Neurophysiol 1998; 79(2): 1092-7.
- Berardelli A, Rothwell JC, Thompson PD, Hallett M. Pathophysi-[15] ology of bradykinesia in Parkinson's disease. Brain 2001; 124(Pt 11): 2131-46.
- [16] Catalan MJ, Ishii K, Honda M, Samii A, Hallett M. A PET study of sequential finger movements of varying length in patients with Parkinson's disease. Brain 1999; 122 (Pt 3): 483-95.

This is an open access article licensed under the terms of the Creative Commons Attribution Non-Commercial License (http://creativecommons.org/licenses/by-nc/3.0/) which permits unrestricted, non-commercial use, distribution and reproduction in any medium, provided the work is properly cited.

Revised: August 15, 2008 Accepted: August 20, 2008 © Mintzopoulos et al.; Licensee Bentham Open.